

DEEP OSCILLATION CASE STUDY

BEFORE TREATMENT 30/09/2014

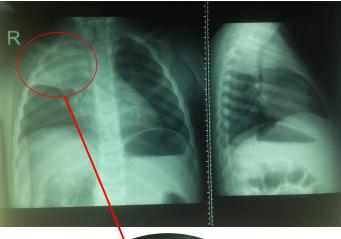

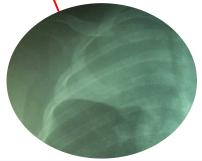

CHEST X-RAYS (2 VIEWS PA AND LATERAL):

The trachea is pulled to the right.

There is complete opacification to the right upper lobe.

Features are in keeping with a lobar pneumonia.

No visible effusions noted.

Costophrenic angles are sharp.

Please correlate with clinical findings.

Thank you for your referral.

Regards

DR ZI EBRAHIM

/IH

AFTER TREATMENT 04/10/2014

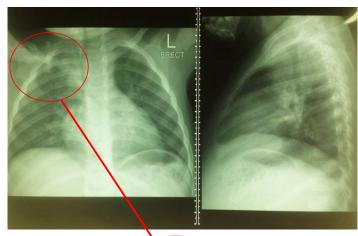

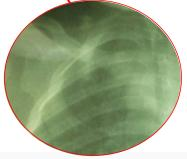

CHEST:

The trachea and mediastinum is central.

The cardiothoracic index is normal for the patients age.

Both lung fields show patchy veiling and opacification with hilar regions.

No pleural effusions.

The visualized soft tissues and bony elements are normal.

Findings are in keeping with lobar bronchopneumonia.

Thank you for your referral.

Regards

Dr M Naude

/hc



J VERSTER PHYSIO THERAPIST PO BOX 54625 NINAPARK

0156

PR 7222483

TEL (012)5422826

CELL 082 896 7888

Email: chagne@mweb.co.za

10/11/2014

Attention:

PHYSIO WELLNESS

DEWALD

RE: DEEP OSSILATION

PATIENT: THABANG LEBEPE (MNDAWENI)

Goodday

Writer refer to treatment on the aforesaid patient Thabang Lebepe.

We have treated the patient from 30/09/2014 until 06/10/2014. On the 30^{th} of September 2014 the referring Dr CT Kuzwayo requested a chest Xray .

The X ray report revealed total consolidation of the right upper lobe.

Treatment commenced on the 01st of October2014, treatment plan as follows:

Deep Ossilation

25Hz-40Hz (10min).

Patient position was changed to Fowlers (5min).

Also to Left Lateral (side) (5min) for the remaining time of treatment.

We also did suction of the upper respiratory tract and nostrils.

The patient's cough was productive.

The patient was treated twice daily for 3 consecutive days.



A follow up X Ray was done on the 04th of October 2014 to evaluate the condition.

The X ray report revealed that the right upper lobe was cleared .

Patient was treated for a following 2days in hospital where after the patient was discharged.

The patient had a follow up at the rooms of Dr CT Kuzwayo and the condition was satisfactory. There was no complaints of coughing and or flem.

Yours truly

J VERSTER

CELL 0828967888



Dr's Oosthuysen & Engelbrecht Radioloë/Radiologists Ingelyf/Incorporated

Radioloë/Radiologists Ingelyf/Incorporated PR 0315877 Level 3 B-BBEE Contributor

Netcare Moot Hospital

572-18th Avenue RIETFONTEIN 2012 330 1614/5 1012 331 2092

P/Bag x40173 ARCADIA 0007 Netcare Akasia Hospital

Heinrich Avenue **AKASIA 2012** 549 2270 **3012** 549 1695

Accounts

582-18thAvenue **RIETFONTEIN**☎012 331 7068

᠍012 331 7069

₃086 634 8107

Dr AJ Oosthuysen (MBChB, MMED RAD) Dr AME Engelbrecht (MBChB, MMED RAD) Dr ZI Ebrahim (MBChB, MMED RAD, FC RAD)

PATIENT:

LEBEPE, THABANG J TJ MAST

REFERRED BY:

KUZWAYO, CT DR

<u>DATE:</u> 30/09/2014 <u>ACC. NO.:</u> AK185386

CHEST X-RAYS (2 VIEWS PA AND LATERAL):

The trachea is pulled to the right.

There is complete opacification to the right upper lobe.

Features are in keeping with a lobar pneumonia.

No visible effusions noted.

Costophrenic angles are sharp.

Please correlate with clinical findings.

Thank you for your referral.

Regards

DR ZI EBRAHIM

/IH



Dr's Oosthuysen & Engelbrecht

Radioloë/Radiologists Ingelyf/Incorporated PR 0315877 Level 3 B-BBEE Contributor

Netcare Moot Hospital

572-18th Avenue **RIETFONTEIN**© 012 330 1614/5
© 012 331 2092

P/Bag x40173 ARCADIA 0007 Netcare Akasia Hospital

Heinrich Avenue **AKASIA 2012** 549 2270 **1012** 549 1695

Accounts

582-18thAvenue RIETFONTEIN **☎** 012 331 7068 **월** 012 331 7069 **월** 086 634 8107

Dr AJ Oosthuysen (MBChB, MMED RAD) Dr AME Engelbrecht (MBChB, MMED RAD) Dr ZI Ebrahim (MBChB, MMED RAD, FC RAD)

PATIENT:

REFERRED BY: DATE: ACC. NO.: LEBEPE, THABANG J TJ MAST

KUZWAYO, CT DR 04/10/2014 AK185541

CHEST:

The trachea and mediastinum is central.

The cardiothoracic index is normal for the patients age.

Both lung fields show patchy veiling and opacification with hilar regions.

No pleural effusions.

The visualized soft tissues and bony elements are normal.

Findings are in keeping with lobar bronchopneumonia.

Thank you for your referral.

Regards

Dr M Naude

/hc